

Gall bladder

1-mucosa

a-simple columnar epithelium, folded.

b-lamina propria:loose c.t+lymphatic tissue.

2-submucosa merge with lamina propria.

3-fibromuscular coat: smooth muscle .+elastic
fibers

4-peri muscular c.t wide zone of elastic fibers.

5-advevtitia and serosa.



Gall Bladder w/ folded Mucus Membrane



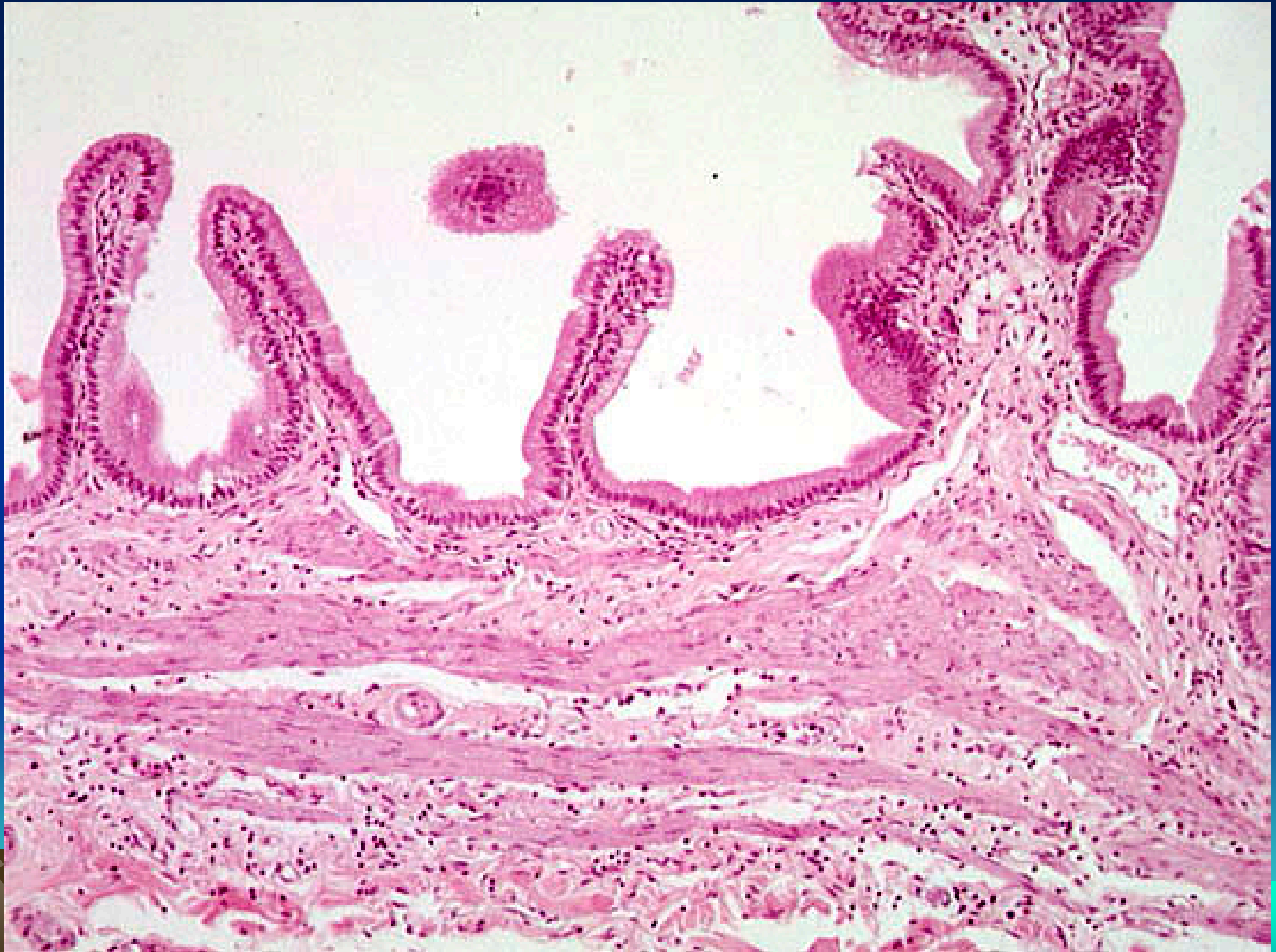

Gall Bladder – Absorptive Simple Columnar

