

Pancreatic tumor in the present they are of exocrine as benign and malignant and endocrine tumor of islets of Langerhans in endocrine of Pancreas. again as benign and malignant. the tumor they were of various malignancy but it appeared that exocrine Pancreatic carcinoma is highly malignant and can be compared with the severely aggressive malignant exocrine Pancreatic tumor in human. the work of those tumor about two years.



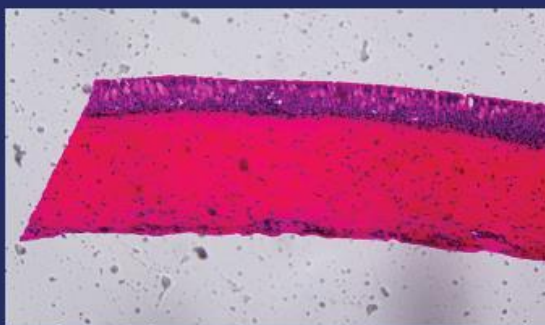

Bahaa Al-Sereah  
Saleh Kadim Majeed  
Zainab khudeir

Assistant Professor Bahaa Al-Sereah, I have already over (40) published papers. furthermore also i have about (8) published scientific books in various fields in pathology and toxicological pathology

## Pancreatic Tumor & Interstitial (leydig) Testicular Tumor in Aging Rat

Light Microscopic Study



978-613-9-57508-4

LAP LAMBERT  
Academic Publishing